

U.S. DISTRICT COURT
NORTHERN DISTRICT OF ILLINOIS
EASTERN DIVISION

FILED
12/3/2021

JF

THOMAS G. BRUTON
CLERK, U.S. DISTRICT COURT

SCANNED at MENARD and E-mailed
12-3-21 by JB 9 pages
Date initials No.

ALLEN BROWN JR }
DON RIPPERT, et al } CASE No 10 C 4603
Plaintiffs }
v. } JUDGE JORGE L. ALONSO
ROB JEFFREYS, et al }
Defendants }

MOTION TO INFORM

- 1) NOW COMES ALLEN BROWN JR #53255 AT MENARD CORRECTIONAL CENTER IDOC. A CLASS MEMBER IN THE ABOVE ACTION TO INFORM THE COURTS.
- 2) FIRSTLY, I WOULD LIKE TO THANK THE COURTS FOR DIRECTING MY FILING TO CLASS COUNSEL. MS. CAMILLE BENNETT CONTACTED ME TO AIDE ME AND INVESTIGATE.
- 3) SECONDLY, THE NURSING SHORTAGE IS STILL PERSISTING. THERE WERE SOME TEMPORARY HIRES, BUT THERE IS STILL A DEFICIT

4) I INSERTED METAL INTO MY PENIS ON 11/19/2021. I WAS SENT TO CARBONDALE MEMORIAL HOSPITAL WHERE THE UROLOGY DEPARTMENT REFUSES TO TREAT ME. MY PENIS IS INFLAMMED AND ITS SWOLLEN AND IT HURTS TO DO ANYTHING, WALK URINATE etc.

5.) I KEEP DROPPING SICK CALL REQUESTS BUT NURSING WONT SEE ME AND GET ME HELP.

6.) ALSO, I STILL HAVENT GOTTEN ANY EYEGLASSES

7) ATTACHED IS MY HOSPITAL PAPER WHERE UROLOGY LEFT THE METAL IN MY PENIS.

8) THANK YOU AND I HOPE YOU APPRECIATE THE UPDATE

Respectfully,


Allen Brown Jr # R53255
PO Box 1000 Menard CA.
Menard, IL 62259

Brown, Allen

MRN: 1530990

ED

11/19/2021 - 11/20/2021 (5 hours)

Status: Discharged

SIH Memorial Hospital of
 Carbondale

Last attending: Kevin M Martin, DO • with Treatment team

Primary impression: Swallowed foreign body, initial encounter

Chief complaint: Penis Injury

ED Provider Notes

Kevin M Martin, DO (Physician) • Emergency Medicine

HPI

Chief Complaint

Patient presents with

- Penis Injury

HPI

Male patient reports multiple inserted and ingested foreign bodies. He states that he full did a paperclip so that there were no sharp pins, and inserted this into his urethra. He reports that he folded a stable so that there were no sharp pins and inserted it between his eye and his eyelid. He denies any eye pain, vision change. He denies any eyelid pain. He also reports using a screw to cut himself in multiple locations. He also reports that he ingested multiple metal items, including a "homemade fishhook made out of multiple metal pieces ". He denies any desire to kill himself. He states that he did this "because the doctor put me on Haldol, he knows I am allergic to that ". He refuses to provide any other specific reason that he performed all of these behaviors. He denies any chest pain, abdominal pain. He denies any throat pain. He believes that all of the ingested foreign bodies were swallowed and went to his stomach. He states they were all metallic. They deny any other complaints or concerns at this time. They deny any improving or worsening factors.

Signed Nursing Notes

Brittany N Long, RN 11/19/2021 19:59

"I swallowed a screw, a home made fish hook. Two pieces of extension cord, and I shoved a paperclip up my penis"

Patient is aox4, arrives in shackles with CO present. Airway patent.

Patient History

Past Medical History:

Diagnosis

- History of self-harm
pt could not remember an approximated date
- Hypothyroidism
- Tardive dyskinesia

Date

Past Medical History Pertinent Negatives:

Diagnosis

- Complication of anesthesia

Date Noted

10/08/2021

Past Surgical History:

Procedure

Laterality

Date

- PR CYSTOURETHROSCOPY
Procedure: CYSTOSCOPY, REMOVAL OF FOREIGN BODIES; Surgeon: Srinivas Rajamahanty, MD; Location: SIH MHC OR; Service: Urology
- PR ESOPHAGOGASTRODUODENOSCOPY
Procedure: EGD (ESOPHAGOGASTRODUODENOSCOPY); Surgeon: Shivaprasad Marulendra, MD; Location: SIH MHC OR; Service: Gastroenterology
- PR REMOVAL OF SCROTAL FOR.BODY
Procedure: REMOVAL OF FOREIGN BODY FROM SCROTUM AND PENIS; FOLEY CATHETER PLACEMENT; Surgeon: Amar Y Rawal, MD; Location: SIH MHC OR; Service: Urology

N/A

10/15/2021

N/A

8/26/2021

N/A

8/26/2021

History reviewed. No pertinent family history.

Social History

Tobacco Use

- Smoking status: Never Smoker
- Smokeless tobacco: Never Used

Substance Use Topics

- Alcohol use: Not Currently
- Drug use: Not Currently

Review of Systems

Review of Systems

All other systems reviewed and are negative.

Physical Exam

ED Triage Vitals [11/19/21 1959]

Temperature	Heart Rate	Resp Rate	Blood Pressure	Pulse Oximetry
36.8 °C (98.2 °F)	64	17	(l) 141/97	100 %
Temp Source	Heart Rate Source	Patient Position	BP Location	FiO2 (%)
Scanner	Monitor	Sitting	Left arm	-

Physical Exam

Vitals and nursing note reviewed.

Constitutional:

General: He is not in acute distress.

Appearance: He is well-developed. He is not diaphoretic.

HENT:

Head: Normocephalic and atraumatic.

Mouth/Throat:

Pharynx: No oropharyngeal exudate.

Eyes:

General: No scleral icterus.

Right eye: No discharge.

Left eye: No discharge.

Conjunctiva/sclera: Conjunctivae normal.

Pupils: Pupils are equal, round, and reactive to light.

Comments: No evidence of open globe. No increased fluorescein uptake or Seidel sign. Single blunt ended metallic foreign body consistent with full did stable noted in the lower lid margin, with removed atraumatically with hemostats.

Neck:

Trachea: No tracheal deviation.

Cardiovascular:

Rate and Rhythm: Normal rate and regular rhythm.

Heart sounds: Normal heart sounds. No murmur heard.

No friction rub. No gallop.

Pulmonary:

Effort: Pulmonary effort is normal. No respiratory distress.

Breath sounds: Normal breath sounds. No stridor. No wheezing or rales.

Chest:

Chest wall: No tenderness.

Abdominal:

General: Bowel sounds are normal. There is no distension.

Palpations: Abdomen is soft. There is no mass.

Tenderness: There is no abdominal tenderness. There is no guarding or rebound.

Hernia: No hernia is present.

Comments: Fully benign abdominal exam to deep palpation.

Genitourinary:

Comments: Circumcised. No blood at meatus. No hematoma or deformity.

Musculoskeletal:

General: No tenderness or deformity. Normal range of motion.

Cervical back: Normal range of motion and neck supple.

Lymphadenopathy:

Cervical: No cervical adenopathy.

Skin:

General: Skin is warm and dry.
Capillary Refill: Capillary refill takes less than 2 seconds.
Coloration: Skin is not pale.
Findings: No erythema or rash.



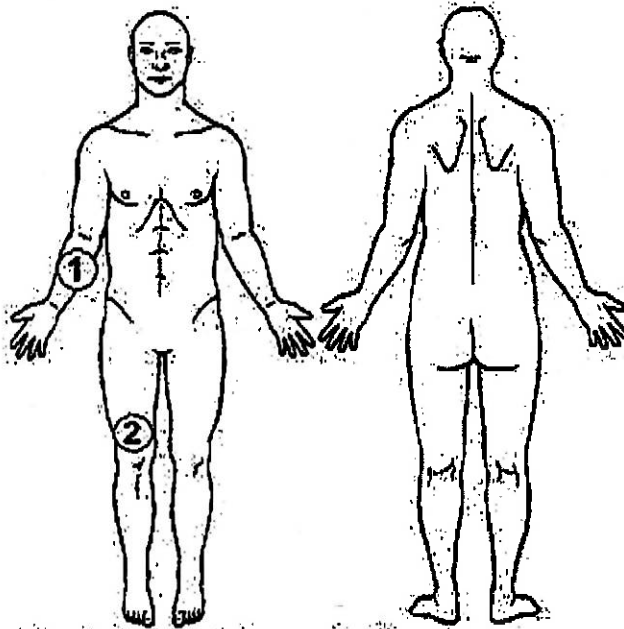

2: Multiple lacerations following scars, subcutaneous depth. No evidence of puncture or foreign contamination. None deeper than subcutaneous depth.

Neurological:

Mental Status: He is alert and oriented to person, place, and time.
Cranial Nerves: No cranial nerve deficit.
Motor: No abnormal muscle tone.
Coordination: Coordination normal.
Deep Tendon Reflexes: Reflexes are normal and symmetric. Reflexes normal.

Psychiatric:

Behavior: Behavior normal.
Thought Content: Thought content normal.
Judgment: Judgment normal.

ED Course & MDM

Labs Reviewed
2019 NOVEL CORONAVIRUS SARS-COV-2 BY PCR -
Normal

Result	Value
SARS-CoV-2 by PCR	Negative

2019 NOVEL CORONAVIRUS SARS COV-2 BY PCR (1
HOUR, IN-HOUSE)

No results found.

Medications
lactated ringer's (LR) infusion (has no administration in time
range)
neomycin-bacitracinZn-polymyxinB (NEO-POLYCIN)
3.5-400-5,000 mg-unit-unit ointment 1 application (1
application Topical Given 11/19/21 2030)

MDM

I discussed all currently available information directly with Dr. McCain with GI who agrees to
consultation on this patient. He is coming in, and contacting the OR team.
I also discussed all currently available information with Dr. Hatchett with urology, both in person
and via secure messaging application. He states that this isn't an emergency. He additionally
states he is going to contact the prison physician Monday, discuss the case with them, and aid
with patient being referred to an appropriate urologist for definitive removal.

New Prescriptions

No medications on file

Clinical Impression: as of Nov 19 2342
Swallowed foreign body, initial encounter
Foreign body in urethra, initial encounter
Foreign body of left eyelid

Kevin M Martin, DO
11/19/21 2342

Other Notes

All notes

 Consults from Robert L Hatchett, MD (Urology)

Additional Orders and Documentation

 **Results**
Imaging
Microbiology

 **Meds**

 **Orders**
Procedures

 **Flowsheets**

SmartForms: SIH ED E&M CODING

Encounter Info: History, Allergies, Detailed Report, Vitals

Media

From this encounter

[Media Unavailable] Operative Record - Scan on 11/19/2021

Clinical Impressions

Primary: Swallowed foreign body, initial encounter T18.9XXA

Foreign body in urethra, initial encounter T19.0XXA

Foreign body of left eyelid S00.252A

Disposition

 Send to OR

Condition: Stable

AVS Signature Page (Printed 11/20/2021)

Medication Changes

As of 11/20/2021 1:32 AM

None

Expected Medication List at Discharge

As of 11/20/2021 1:32 AM

	Refills	Start Date	End Date
acetaminophen (TYLENOL) 325 mg tablet Take 650 mg by mouth 2 (two) times a day - oral Patient-reported medication			
cephalexin (KEFLEX) 500 mg capsule Take 500 mg by mouth 2 (two) times a day - oral Patient-reported medication			
erythromycin (ROMYCIN) ophthalmic ointment Apply 1 application to both eyes 2 (two) times a day - Both Eyes Patient-reported medication			
levothyroxine (SYNTHROID) 25 mcg tablet Take 25 mcg by mouth daily - oral Patient-reported medication			
meloxicam (MOBIC) 7.5 mg tablet Take 15 mg by mouth daily - oral Patient-reported medication			
methocarbamol (ROBAXIN) 500 mg tablet Take 500 mg by mouth 2 (two) times a day - oral			

	Refills	Start Date	End Date
Patient-reported medication			
olanzapine			
OLANzapine (ZyPREXA) injection			
Inject 15 mg into a large muscle nightly IF ORAL DOSE REFUSED - intramuscular			
Patient-reported medication			
OLANzapine (ZyPREXA) 15 mg tablet			
Take 15 mg by mouth nightly - oral			
Patient-reported medication			

Care Timeline

11/19
 11/19 ● Arrived
 1953
 11/19 ● neomycin/bacitracin/polymyxinB 1 application
 2030
 11/19 ● X-ray pelvis 1 or 2 views
 2044
 11/19 ● X-ray neck soft tissue
 2044
 11/19 ● X-ray chest 1 view
 2045
 11/19 ● X-ray abdomen 1 view
 2045
 11/19 ● 2019 Novel Coronavirus SARS-CoV-2 by PCR
 2055
 11/19 ● 2019 Novel Coronavirus SARS-COV-2 by PCR (1 Hour, In-House)
 2055
 11/19 ● Orifice Foreign Body Removal
 2209
 11/19 ● Ringer's solution,lactated 50 mL/hr
 2344
 11/19 ● EGD (ESOPHAGOGASTRODUODENOSCOPY) WITH FOREIGN BODY REMOVAL
 2350
 11/20
 11/20 ● PHILIPS WAVEFORM
 0025
 11/20 ● Discharged
 0132

[More Details](#)